Expression Patterns of VEGF and Flk-1 in Human Endometrium during the Menstrual Cycle

Tsung-Hsuan Lai [1, 2, 3], Nikos Vlahos [4], Ie-Ming Shih [5], Yulian Zhao [5*]

1- Department of Obstetrics and Gynecology, Cathay General Hospital, Taipei City, Taiwan
2- Institute of Systems Biology and Bioinformatics, National Central University, Hongli City, Taoyuan County, Taiwan
3- Fu Jen Catholic University School of Medicine, New Taipei City, Taiwan
4- Second Department of Obstetrics and Gynecology, University of Athens Medical School, Aretaieion Hospital, Athens, Greece
5- Department of Gynecology and Obstetrics, School of Medicine, Johns Hopkins University, Baltimore, United States

* *Corresponding Author:*
Yulian Zhao, Department of Gynecology and Obstetrics, School of Medicine, Johns Hopkins University, 10751 Falls Road, Suite #280, Lutherville, MD 21093, Office: 410-583-2762, USA
E-mail:
zhao1@jhmi.edu

Abstract

Background: The VEGF is essential in the process of tissue remodeling and angiogenesis. Limited data is available on the expression and regulation of VEGF and its receptors in the human endometrium. The aim of this study was evaluation of expression patterns of VEGF and Flk-1 in human endometrium during the menstrual cycle.

Methods: Sixty paraffin-embedded blocks of endometrial tissues from the patients with normal menstrual cycles were obtained. Tissue samples were assembled into tissue microarray slides and classified by histological dating into five phases: the proliferative (n=14), peri-ovulatory (n=9), early-secretory (n=12), mid-secretory (n=11) and late-secretory (n=14) phases. Immunohistochemical staining was performed using VEGF or Flk-1 monoclonal antibodies. The intensity of immunostaining was evaluated by the semi-quantitative scoring method (HSCORE). Kruskal-Wallis one-way analysis of variance and Scheff's post-hoc test were used for statistical analysis. A p-value of <0.05 was considered statistically significant.

Results: VEGF and Flk-1 were expressed in the three components of the endometrium at various phases of the menstrual cycle. In the stroma, the expression of VEGF varied among the phases (p<0.05). The expression of Flk-1 in the luminal and glandular epithelium revealed stronger intensity of immunostaining as compared with the stroma at the different phases (p<0.05). The level of Flk-1 expression also showed significant differences among the phases in the glandular epithelium with greatest expression at late-secretory phase (p<0.05).

Conclusion: Temporal and spatial distribution of VEGF and Flk-1 expression in the three components of human endometrium during menstrual cycle suggests the functional role of angiogenesis in the remodeling process of endometrial tissue.

Introduction

Human endometrium undergoes regular cycles of growth and breakdown and has long been recognized as one of a few tissues where significant angiogenesis occurs on a physiological basis (1). Angiogenesis is fundamental for human endometrial development and differentiation which are necessary for implantation. These vascular changes are thought to be mediated by the vascular endothelial growth factor (VEGF) and its specific receptors (2, 3). Six members of the VEGF family, VEGF-A, VEGF-B, VEGF-C, VEGF-D, VEGF-E and placental growth factor (PlGF) have been identified to date. These growth factors exert their activity through activation of three types of

receptors: VEGFR-1 (flt-1), VEGFR-2 (flk-1/KDR), and VEGFR-3 (flt-4) (1, 4, 5). Of those, VEGFR-2 (flk-1) seems to be mainly involved in the formation of primitive endothelial tubular structures after binding with VEGF-A and VEGF-C (6).

Human endometrium expresses all of the splice variants of VEGF (7). As an estrogen-responsive angiogenic factor that varies throughout the menstrual cycle, VEGF may be important in both physiological and pathological angiogenesis of human endometrium (8).

VEGF is involved in several functions of the female reproductive system, such as ovulation, periodical changes of the endometrium, embryo implantation and development. In addition, dysregulation of VEGF seems to play a key role in conditions such as preeclampsia and fetal intrauterine growth restriction (9). Previous studies have shown that VEGF and its receptors are expressed in the mouse and rabbit endometrium and probably participate in the increased angiogenesis and vascular permeability necessary for implantation (10, 11). Deficient expression of VEGF and its receptors in mice result in poor development of vascular network in the endometrium leading to implantation failures and abortions (12). Expression of VEGF and its receptors is significantly increased during the post-ovulation and around the peri-implantation period. It appears that the expression of VEGF is highly regulated in a temporal and spatial manner at the early stage of implantation (1).

Knowledge on the expression and regulation of VEGF and its receptors in human endometrium during menstrual cycle is still limited and the results are controversial. A previous study reported that the expression of VEGF receptors (Flt-1 and Flk-1/KDR) is temporarily regulated according to the phase of the cycle and these changes are responsible for VEGF actions on endometrial vascular growth and permeability (2). Sugino et al. reported that VEGF, Flk-1 and Flt-1 were differentially expressed in the endometrial epithelium and stroma during the proliferative and secretory phases (3). VEGF receptors exhibited the strongest expression during the beginning of the secretory phase, coinciding with the developing endometrial edema and formation of a complex subepithelial capillary plexus (13, 14).

The aim of this study was to investigate the expression pattern of VEGF and flk-1 in three components (luminal epithelium, glandular epithelium and stroma) of human endometrium during different phases of menstrual cycle using tissue microarray (TMA) analysis. To date, the expression pattern of VEGF and Flk-1 during the menstrual cycle has not been investigated thoroughly in such a manner.

Methods

The study was performed at the Johns Hopkins University School of Medicine and the Institutional Review Board of Johns Hopkins Hospital approved this study.

Sample collection: Archived paraffin-embedded endometrial samples from 60 normally cycling women (age 23-39) were obtained from the Department of Pathology of the Johns Hopkins Hospital from July 2001 to June 2003. All patients had regular menstrual cycles ranging in length from 28 to 30 days and had not received exogenous hormonal therapy for at least 2 months before the procedure. Women with sexually transmitted diseases, pelvic inflammation diseases, systemic diseases, and any reproductive tract pathology were excluded from the study as well as those with BMI greater than 28. Samples with evidence of endometritis, endometrial polyp, endometrial hyperplasia, or other pathologies were also excluded. The same pathologist examined all of the endometrial samples. The samples were classified histologically according to the criteria of Noyes (15).

Tissue microarray: To allow for a high throughput tissue analysis on paraffin-embedded samples, "tissue chip" approach was used. Tissue microarray (TMA) is a method of harvesting small-core biopsies from a range of standard histological sections and placing them in an array on a recipient paraffin block in such a manner that hundreds of specimens can be analyzed simultaneously. This technique provides a highly efficient, reliable, and high-throughput mechanism for evaluation of protein expression in large cohorts. Therefore, TMA allows a rapid and comprehensive characterization of biomarkers of interest (16). In this study, TMA slides were assembled from formalin-fixed, paraffin-embedded endometrial samples at cores of 1.5 *mm* in diameter for each core and three representative punches from each specimen. The arrays encompassed 180 tissue cores derived from samples of 60 patients. Each tissue core was sectioned in 5 *μm* thickness and affixed to the glass slides. Examples of TMA slides are shown in figure 1.

Immunohistochemistry: Tissue sections were de-

Figure 1. Examples of tissue microarray slides immunostained with VEGF and Flk-1 antibodies

waxed through descending grades of ethanol to distilled water, and pretreated with citra buffer (Vector H3300, Vector Laboratories, Burlingame, CA) in a steamer (HA900; Black & Decker, Hampstead, MD) at 90°*C* for 20 *min*. Immunohistochemical staining was then performed using monoclonal antibodies of anti mouse VEGF (sc-7269) and anti-human Flk-1(sc-6251) (Santa Cruz Biotechnology Inc, CA). Binding of VEGF or Flk-1 was detected by a biotinylated rabbit antimouse secondary antibody, followed by HRP conjugated avidin-biotin perioxidase. For the negative control, additional sections were stained with an anti-human microthalmia transcription factor (MiTF) antibody (clone D5; Department of Pathology, Johns Hopkins Medical Institutes, Baltimore, MD). The primary antibody was detected by using

a Ventana DAB Detection Kit (Ventana-Biotek Solutions, Tucson, AZ). The stained TMA slides were evaluated using a light microscope (Olympus, CH-2, Hitech Instruments, Inc. Edgement, PA). The intensity of staining of the antibody was then analyzed by HSCORE, a semi-quantitative method, which has been shown to have a low intra-observer and inter-observer variability. The HSCORE was calculated using the following equation: HSCORE=Σ Pi (i+1), where i is the intensity of the stained epithelium (1=weak, 2= moderate and 3=strong), and Pi is the percentage of stained epithelial cells for each intensity varying from 0 to 100%.

Statistical analysis: A commercially available statistical package (SPSS13.0, SPSS Inc., Chicago, IL, USA) was used for statistical analysis. Non-parametric Kruskal-Wallis test and one-way analysis of variance (ANOVA) were used to compare differences in the HSCOREs between five phases of the menstrual cycle. When there was a significant difference in the main effect, Scheff's post-hoc test was performed to identify the significant differences between the phases. A p-value of less than 0.05 was considered statistically significant.

Results

Out of the 60 samples selected in the study, 23 were obtained from patients who had undergone hysterectomy for uterine leiomyoma and the remaining 37 were biopsies as a part of infertility evaluation. The samples were divided into five groups according to the day of sampling: proliferative (days 7-12, n=14), peri-ovulatory (days 13-15, n=9), early-secretory (days 16-18, n=12), mid-secretory (days 19-21, n=11) and late-secretory (days 24-26, n=14) phases. Demographic data of the patients is shown in table 1. Mean age and BMI of the patients among groups were similar (p>0.05).

VEGF and Flk-1 were immunolocalized in the luminal epithelium, glandular epithelium and stroma of the endometrium at various phases of the menstrual cycle (Figures 2 and 3, A-E). No immunoreactivity was detected when a monoclonal antibody MiTF was used as the primary antibody in the negative control staining (Figures 2 and 3, F).

Table 1. The demographic variables of the patients (Mean±SE)

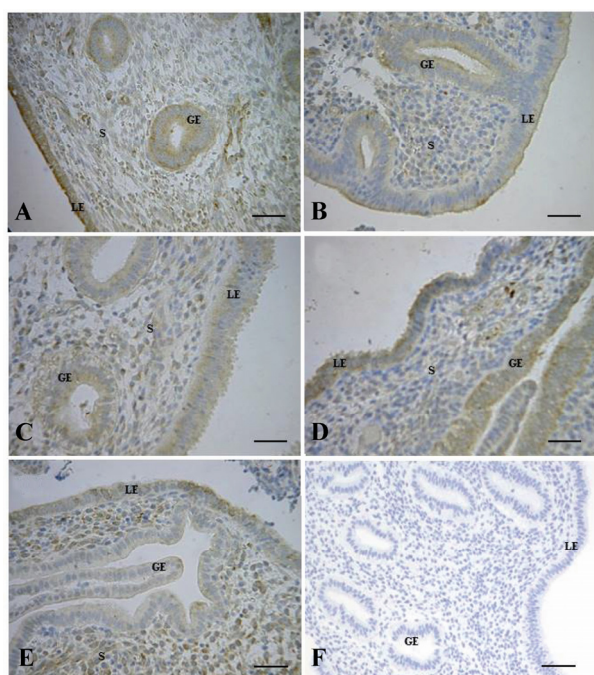| Parameters	Proliferative	Peri-ovulatory	Early-secretory	Mid-secretory	Late-secretory	p-value
No. of subjects	14	9	12	11	14	--
Age (year)	34.0±1.0	34.7±1.3	34.4±1.2	31.1±1.2	33.2±1.0	0.731
BMI (*kg/m²*)	26.6±1.8	23.8±1.9	23.5±1.2	24.8±1.8	24.7±1.3	0.218

Figure 2. Immunohistochemical staining of human endometrium for VEGF. Endometrial tissues at the A: proliferative phase (days 7-12); B: peri-ovulatory phase (days 13-15); C: early-secretory phase (days 16-18); D: mid-secretory phase (days 19-21) and E: late-secretory phase (days 24-26). F: Negative control. LE: Luminal Epithelium; GE: Glandular Epithelium; S: Stroma. Original magnificationx40. Scale bar= 50 μm. The red arrows indicate positive immunostaining

Figure 3. Immunohistochemical staining of human endometrium for Flk-1. Endometrial tissues at the A: proliferative phase (days 7-12); B: peri-ovulatory phase (days 13-15); C: early-secretory phase (days 16-18) D: mid-secretory phase (days 19-21) and E: late-secretory phase (days 24-26). F: Negative control. LE: Luminal Epithelium; GE: Glandular Epithelium; S: Stroma. Original magnification x40. Scale bar= 50 μm. The red arrows indicate positive immunostaining

Table 2 summarizes the HSCOREs of VEGF and Flk-1 in the endometrium during the menstrual cycle. For different locations but the same phase of the cycle, the expression of VEGF showed no statistically significant difference among the different compartments although the immunoreactivity was overall stronger in the luminal and glandular epithelium than that in the stroma (Figures 1A-E, Table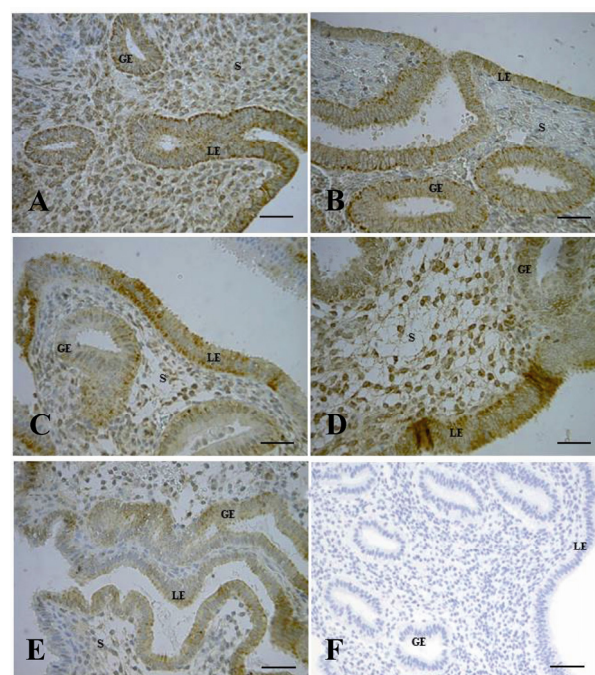 2). Within the luminal epithelium, the expression of VEGF showed a trend of down regulation from the proliferative phase to late-secretory phase. In the glandular epithelium, a stronger staining intensity was observed at the early-secretory phase, and then it trended down towards late-secretory phase. Reactivity of VEGF varied significantly in the stroma between the phases of the cycle (p<0.05), as tested by one-way ANOVA.

Table 2. The expression and distribution of VEGF and Flk-1 at the various phases of the normal cycle

HSCORE (Mean±SE)	Proliferative	Peri-ovulatory	Early-secretory	Mid-secretory	Late-secretory	p-value
VEGF						
Luminal epithelium	0.45±0.21	0.34±0.26	0.33±0.27	0.31±0.26	0.32±0.10	0.430
Glandular epithelium	0.31±0.12	0.30±0.23	0.41±0.30	0.34±0.32	0.33±0.17	0.665
Stroma	0.25±0.0	0.16±0.08	0.23±0.07	0.26±0.12	0.31±0.10	0.047 (p<0.05) [a]
Flk-1						
Luminal epithelium	1.99±0.79	1.83±0.54 [b]	1.88±0.46 [c]	1.71±0.65	2.27±0.58 [d]	0.121
Glandular epithelium	1.74±0.74	1.79±0.51 [b]	2.13±0.32 [c]	1.83±0.63	2.24±0.53 [d]	0.043 (p< 0.05) [a]
Stroma	1.29±0.67	1.20±0.42 [b]	1.27±0.42 [c]	1.36±0.51	1.59±0.53 [d]	0.363

a: Significant differences were observed in the stroma among the phases (p<0.05); b: Significant differences at the peri-ovulatory phase were observed between luminal epithelium and stroma and between glandular epithelium and stroma (p<0.05); c: Significant differences at the early-secretory phase were observed between luminal epithelium and stroma and between glandular epithelium and stroma (p<0.05); d: Significant differences at the late-secretory phase were observed between luminal epithelium and stroma and between glandular epithelium and stroma (p<0.05)

Expression of Flk-1 showed distinct patterns and changes during the menstrual cycle (Figures 2A-E, Table 2). A stronger staining intensity was detected in the luminal and glandular epitheliums in all phases of the menstrual cycle, while the greatest intensity was seen during late-secretory phase in the three components of the endometrium. The expression of Flk-1 was weaker in the stroma as compared to the luminal and glandular epithelium at the peri-ovulatory, early-secretory and late-secretory phases ($p<0.05$) (Table 2).

Discussion

The human endometrium is a dynamic tissue that undergoes cyclic proliferation and differentiation controlled by a sequential and carefully timed interplay of various hormonal and environmental changes. The physiological changes in the endometrium during the menstrual cycle are associated with profound angiogenesis. Vascular endothelial growth factor is a key regulator of angiogenesis and vascular function. Studies have demonstrated VEGF expression in the human endometrium. VEGF stimulates endothelial cell proliferation, permeability, migration and assembly into capillary tubes (17).

In a previous study on expression of VEGF and its receptors in human endometrium during menstrual cycle and in early pregnancy, Sugino et al. reported that VEGF and its receptor Flk-1 (KDR) were expressed in both glandular epithelial and stoma cells during the mid-secretory phase as well as in decidual cells of early pregnancy (3). With a limited number of cases, the study failed to show the expression of VEGF and its receptors in luminal epithelium. In the present study, an attempt was made to investigate the temporal and spatial distribution of VEGF and its receptor Flk-1 in the luminal epithelium, the glandular epithelium and the stroma of the endometrium throughout the menstrual cycle using a high throughput tissue microarray analysis, which can efficiently investigate the gene expression patterns in a sizable number of samples simultaneously. The expression of VEGF and Flk-1 were identified in all of the three components of the endometrium. The immunoreactivity of VEGF in the luminal and glandular layers of the endometrium was overall stronger than that in the stroma where the VEGF expression differed significantly between the phases of the cycle. While the expression of VEGF in the luminal epithelium showed a trend of down regulation from the proliferative phase to

late-secretory phase, stronger intensity of Flk-1 was detected in the luminal and glandular epitheliums in all phases of the menstrual cycle with greatest intensity during late-secretory phase. Our findings are similar to previous reports (18, 19). Torry et al. (18) detected strong vascular endothelial growth factor immunoreactivity in the glandular epithelial cells of the secretory endometrium with no discernible immunoreactivity in stroma cells. Observation by Naresh's group (19) showed that glandular expression of VEGF was higher as compared to stromal compartment. Meduri et al., using immunocytochemistry and computerized image analysis of the endometrial functionalis, showed that the number of capillaries immunostained for Flk-1/KDR was maximal during the proliferative phase, while co-expression of Flk-1/KDR and Flt-1 peaked during the mid-secretory period, in synchrony with the characteristic increase of endometrial microvascular density and permeability (2). Recent studies have reported that the role of VEGF in the early angiogenic processes is associated with postmenstrual regeneration of the endometrium (20). VEGF is essential for the rapid burst of angiogenesis that occurs during postmenstrual repair and in the early proliferative phases in the primate endometrium, and further plays a role in re-epithelialization of the endometrium. The temporal and spatial distribution of VEGF and its receptor would thus appear to be related to the process of menstruation.

The expression of VEGF in the human endometrium is reportedly regulated by ovarian steroid hormones. Estrogen has been found to induce VEGF expression in the stromal layer of the uterus in rodents, as well as in cultured human uterine stromal cells (21). Ovarian sex hormones may also regulate VEGF activities through modulating the expression and function of the VEGF receptors. Administration of estrogen plus progesterone enhanced the levels of expression for VEGF and its receptors (3). In isolated endometrial stromal cells from proliferative phase endometrium, incubated with estrogen and medroxyprogesterone acetate for 18 days, expression of VEGF and KDR mRNAs was significantly increased, whereas flt-1 mRNA expression was not affected (3). In the present study, Flk-1 expression showed distinct patterns and changes during the phases of the cycle. The expression of Flk-1 predominantly increased at the peri-ovulatory and early-secretory phases in the glandular epithelium of the endometrium, when estradiol levels reached their peak

during the natural cycle, suggesting that Flk-1 expression was closely associated with cycling steroid hormone changes. A recent study by Herve et al. showed that 17 beta-estradiol up-regulates Flk-1/KDR expression *in vivo* in endothelial cells mainly through the modulation of VEGF by a paracrine mechanism (22). The findings of the present study on a high level of Flk-1 expression in the luminal and glandular epithelium (Table 2) may suggest the role of Flk-1 in the preparation of the endometrium for vascularization and implantation.

A recent review by Okada et al. summarized regulations of decidualization and angiogenesis in the human endometrium (17). Following treatment with estrogen, increase in VEGF and decrease in sVEGFR-1 production, and consequential increase in VEGF/sVEGFR-1 ratio appears to be a sustained and ongoing process designed to promote growth and development of the endometrium during the advancing stages of the menstrual cycle at the local level. In addition, co-treatment with the progesterone receptor antagonist RU-486 reverses this inhibition of estrogen-stimulated VEGF, suggesting a pathway by which progestins may reduce the production of these factors through the progesterone receptor (23). Progestins are known to initiate down regulation of the estrogen receptor in the human endometrium *in vivo* as well as *in vitro*, and therefore the inhibition of VEGF may be caused by the decrease in estrogen receptor levels (23). In our study, variation in the expression of VEGF in stroma and differential expression of Flk-1 in different compartments during menstrual cycle may reflect the balance of steroid hormone's effect in the dynamic changes of the cycle. The significance of differential expression of VEGF and its receptor at given phases and locations of the endometrium remain to be further studied and elucidated. It was recognized that one of the limitations of this study is lacking the data of measurement for hormones which affect the menstrual cycle. Nevertheless, the strengths of this study include its relatively large sample size, physiological status of the specimens, reliable high throughput semi-quantitative technology, and thorough measurements on the levels of VEGF and Flk-1 expression in the human endometrial tissue in a temporal and spatial manner, which has not been completely investigated in the previous studies. The results reported here may reflect the aspects of endometrial process of angiogenesis during menstrual cycle. Documentation of this study would be a valuable addition to our current understanding and to the bank of literature for the expression and distribution of VEGF and its receptors in human endometrium in physiological conditions.

Conclusion

In summary, it was demonstrated that VEGF and Flk-1 underwent differential expression in the three components of human endometrium at various phases throughout the normal menstrual cycle. The results suggest functional role(s) of these factors in the cycling changes and remodeling process of the endometrium. The molecular mechanisms concerning their regulations require further investigation.

Conflict of Interest

Authors declare that there is no conflict of interest.

References

1. Demir R, Yaba A, Huppertz B. Vasculogenesis and angiogenesis in the endometrium during menstrual cycle and implantation. Acta Histochem. 2010;112 (3):203-14.

2. Meduri G, Bausero P, Perrot-Applanat M. Expression of vascular endothelial growth factor receptors in the human endometrium: modulation during the menstrual cycle. Biol Reprod. 2000;62(2):439-47.

3. Sugino N, Kashida S, Karube-Harada A, Takiguchi S, Kato H. Expression of vascular endothelial growth factor (VEGF) and its receptors in human endometrium throughout themenstrual cycle and in early pregnancy. Reproduction. 2002;123(3):379-87.

4. Achen MG, Jeltsch M, Kukk E, Makinen T, Vitali A, Wilks AF, et al. Vascular endothelial growth factor D (VEGF-D) is a ligand for the tyrosine kinases VEGF receptor 2 (Flk1) and VEGF receptor 3 (Flt4). Proc Natl Acad Sci USA. 1998;95(2):548-53.

5. Olofsson B, Korpelainen E, Pepper MS, Mandriota SJ, Aase K, Kumar V, et al. Vascular endothelial growth factor B (VEGF-B) binds to VEGF receptor-1 and regulates plasminogen activator activity in endothelial cells. Proc Natl Acad Sci USA. 1998;95(20):11709-14.

6. Koolwijk P, Peters E, van der Vecht B, Hornig C, Weich HA, Alitalo K, et al. Involvement of VEGFR-2 (kdr/flk-1) but not VEGFR-1 (flt-1) in VEGF-A and VEGF-C-induced tube formation by human microvascular endothelial cells in fibrin matrices in vitro. Angiogenesis. 2001;4(1):53-60.

7. Charnock-Jones DS, Sharkey AM, Rajput-Williams J, Burch D, Schofield JP, Fountain SA, et al. Identification and localization of alternately spliced mRNAs for vascular endothelial growth factor in human uterus and estrogen regulation in endometrial carcinoma cell lines. Biol Reprod. 1993;48(5): 1120-8.

8. Shifren JL, Tseng JF, Zaloudek CJ, Ryan IP, Meng YG, Ferrara N, et al. Ovarian steroid regulation of vascular endothelial growth factor in the human endometrium: implications for angiogenesis during the menstrual cycle and in the pathogenesis of endometriosis. J Clin Endocrinol Metab. 1996;81(8): 3112-8.

9. Qian Dong, Zhu Cheng. Functions of VEGF in female reproductive system. Chinese Science Bulletin. 2003;48(3):217-22.

10. Das SK, Chakraborty I, Wang J, Dey SK, Hoffman LH. Expression of vascular endothelial growth factor (VEGF) and VEGF-receptor messenger ribonucleic acids in the peri-implantation rabbit uterus. Biol Reprod. 1997;56(6):1390-9.

11. Chakraborty I, Das SK, Dey SK. Differential expression of vascular endothelial growth factor and its receptor mRNAs in the mouse uterus around the time of implantation. J Endocrinol. 1995;147(2): 339-52.

12. Evans PW, Wheeler T, Anthony FW, Osmond C. A longitudinal study of maternal serum vascular endothelial growth factor in early pregnancy. Hum Reprod. 1998;13(4):1057-62.

13. Moller B, Rasmussen C, Lindblom B, Olovsson M. Expression of the angiogenic growth factors VEGF, FGF-2, EGF and their receptors in normal human endometrium during the menstrual cycle. Mol Hum Reprod. 2001;7(1):65-72.

14. Gargett CE, Rogers PA. Human endometrial angiogenesis. Reproduction. 2001;121(2):181-6.

15. Noyes RW, Hertig AT, Rock J. Dating the endometrial biopsy. Am J Obstet Gynecol. 1975;122(2): 262-3.

16. Parker RL, Huntsman DG, Lesack DW, Cupples JB, Grant DR, Akbari M, et al. Assessment of interlaboratory variation in the immunohistochemical determination of estrogen receptor status using a breast cancer tissue microarray. Am J Clin Pathol. 2002;117(5):723-8.

17. Okada H, Tsuzuki T, Shindoh H, Nishigaki A, Yasuda K, Kanzaki H. Regulation of decidualization and angiogenesis in the human endometrium: mini review. J Obstet Gynaecol Res. 2014;40(5):1180-7.

18. Torry DS, Holt VJ, Keenan JA, Harris G, Caudle MR, Torry RJ. Vascular endothelial growth factor expression in cycling human endometrium. Fertil Steril. 1996;66(1):72-80.

19. Naresh B, Sengupta J, Bhargava V, Kinra G, Hu J, Ghosh D. Immunohistological localisation of vascular endothelial growth factor in human endometrium. Indian J Physiol Pharmacol. 1999;43(2): 165-70.

20. Fan X, Krieg S, Kuo CJ, Wiegand SJ, Rabinovitch M, Druzin ML, et al. VEGF blockade inhibits angiogenesis and reepithelialization of endometrium. FASEB J. 2008;22(10):3571-80.

21. Hyder SM, Stancel GM. Regulation of VEGF in the reproductive tract by sex-steroid hormones. Histol Histopathol. 2000;15(1):325-34.

22. Herve MA, Meduri G, Petit FG, Domet TS, Lazennec G, Mourah S, et al. Regulation of the vascular endothelial growth factor (VEGF) receptor Flk-1/KDR by estradiol through VEGF in uterus. J Endocrinol. 2006;188(1):91-9.

23. Okada H, Okamoto R, Tsuzuki T, Tsuji S, Yasuda K, Kanzaki H. Progestins inhibit estradiol-induced vascular endothelial growth factor and stromal cell-derived factor 1 in human endometrial stromal cells. Fertil Steril. 2011;96(3):786-91.